

Anti-MDA5 DM

Hello! I'm Benita Moyers.

Huntsville, Alabama, USA





Anti-MDA5 DM Diagnosis Journey

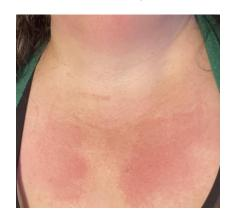

V-Neck Rash



SLIDESMANIA.COM

Muscle fatique and pain / Joint pain / Weak grip

- Pneumonia, low oxygen, & breathing options.
- Rashes on face, neck, chest, and hands.
- Sun sensitivity
- Calcinosis in finger

Dysphagia, voice changes, requiring speech therapy.



Facial Rashes

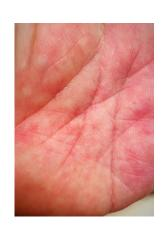

Palmar Rash

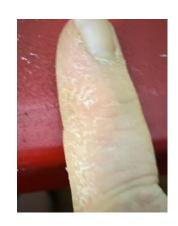

Mechanic's Hands

Calcinosis

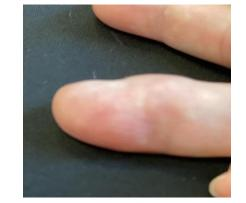





Life Changes with MDA5 DM

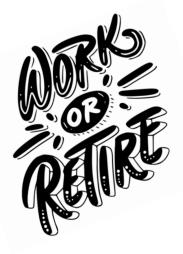



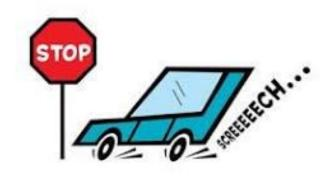

- Retired from teaching on disability
- Stopped speaking and training for Google and state and national education groups.
- Resigned from a multiple boards due to inability to travel.









Major Life Changes with MDA5 DM

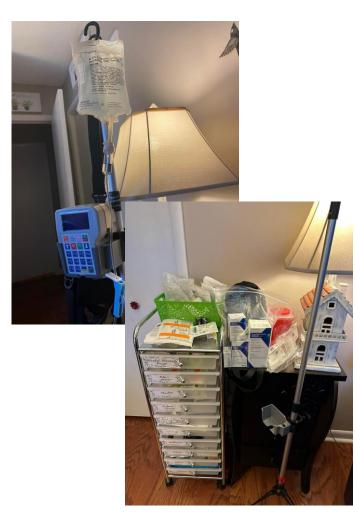

- Accommodations around the house
 - Dishes, pots, and pans down lower
 - Handles in bathroom shower
 - Lift chair
 - Grippers and openers
- IVIG infusions every other week.
- Three immune suppression meds.
- Two heart meds, pain meds, ointments, and more meds...meds
- Magnesium, B12, Vitamin D for deficiencies.

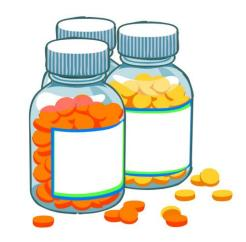







Therapies for Quality of Life

- Physical therapy for muscles, balance, etc.
- Occupational therapy for hands and lymphedema
- Daily compression therapy for lymphedema and pain
- Speech therapy for dysphagia and vocal chord issues
- Breather for lungs
- Acrylic painting, crochet, diamond painting to rebuild fine motor skills and grip strength



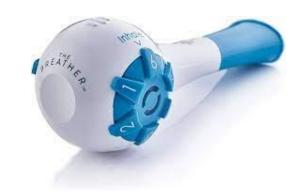





o de la constant de l

Finding a New Purpose

- Started a private Facebook group for MDA5 patients.
 - Over 400 members
- Volunteer with Myositis Support & Understanding
 - Support groups, patient research, board
 - MDA5 Patient survey
- **❖** Keep fighting DM and advocating for a cure!











For questions, please email me or visit the Myositis Support and Understanding table and our Anti-MDA5 abstract poster.

benita@understandingmyositis.org

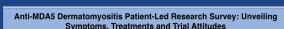

distinct challenges due to its aggressive nature and rapid disease progression. Patients afflicted with this subset often confront heightened severity and varying clinical courses, warranting specialized support. This observational survey conducted by Myositis Support and Understanding (MSU) sought to understand the characteristics of anti-MDA5 DM by collecting meaningful data from this patient cohort and creating an anti-MDA5 DM profile that could be useful in determining more successful management, treatment, and clinical trial design.

Forty-three individuals with DM and positive anti-MDA5 autoantibodies were part of the analysis. Symptoms observed at diagnosis (Fig.1) encompassed common issues like skin problems (93.0%), muscle weakness (74.4%), pain (72.1%), ulcers (58.1%), and arthritis (55.8%). Less common symptoms included lung issues such as Rapidly Progressing-Interstitial Lung Disease (RF ILD) (16.3%) and ILD (30.2%).

Post-diagnosis, persisting skin issues included rashes (88.4%), heliotrope rash (76.7%), mechanics' hands (74.4%). Gottron's papules (67.4%), itching (62.8%) nail fold capillary changes (60.5%), and ulcers (53.5%). Extra-muscular concerns (Fig. 2) comprised pain (67.4%), arthritis (55.8%), and non-rapidly progressive ILD (46.5%). Fatigue (88.4%) and exercise intolerance (55.8%) were also reported.

Most respondents (83.7%) (Fig.3), provided a muscle-compromised score of ≤ 5. Patients were under a variety of treatments, more than half were taking steroids (53.3%) and most were taking three or more medications (63%). Only one respondent endorsed participating n a clinical trial. Main reasons for not participating in a clinical trial (Fig. 4) were largely due to rejuctance towards receiving a placebo (53%) or health risks associated with

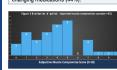

The online survey was fielded across MSU's support groups, completing 46 responses between December 8, 2022, and January 11, 2023.







To our knowledge, this dataset represents the first to gather patient insights regarding disease manifestation clinical evaluations, and perspectives on clinical trial participation within a single myositis-specific antibod MSA) cohort. Thus, the results highlight the importance of patient-centricity in addressing the needs of specific education and disease awareness of the characteristics of this DM subtype can potentially enable earlier diagnoses argeted therapeutic interventions, and monitoring of progression for better patient outcomes

